B16 – SARCOID GRANULOMA-LYMPHNODE



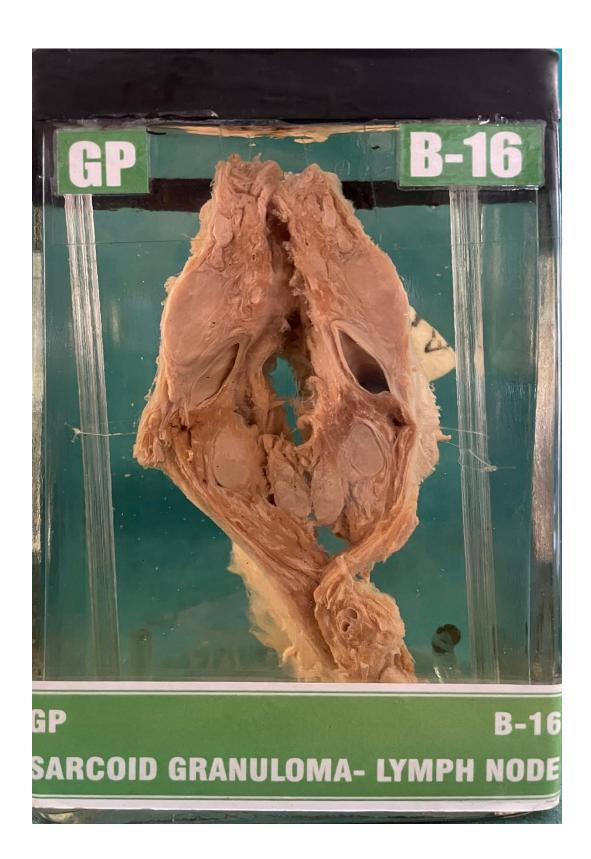

GP B-16

GROSS:- Specimen showing many enlarged lymph nodes of varying sizes with surrounding fibro fatty tissue. The lymph nodes are 5 mm to 15 cm in size, having pale pink coloured cut surface.

MICROSCOPY:- Lymph node architecture is replaced by partly resolved sarcoid granulomas.