

C22 – BENIGN CYSTIC TERATOMA-OVARY



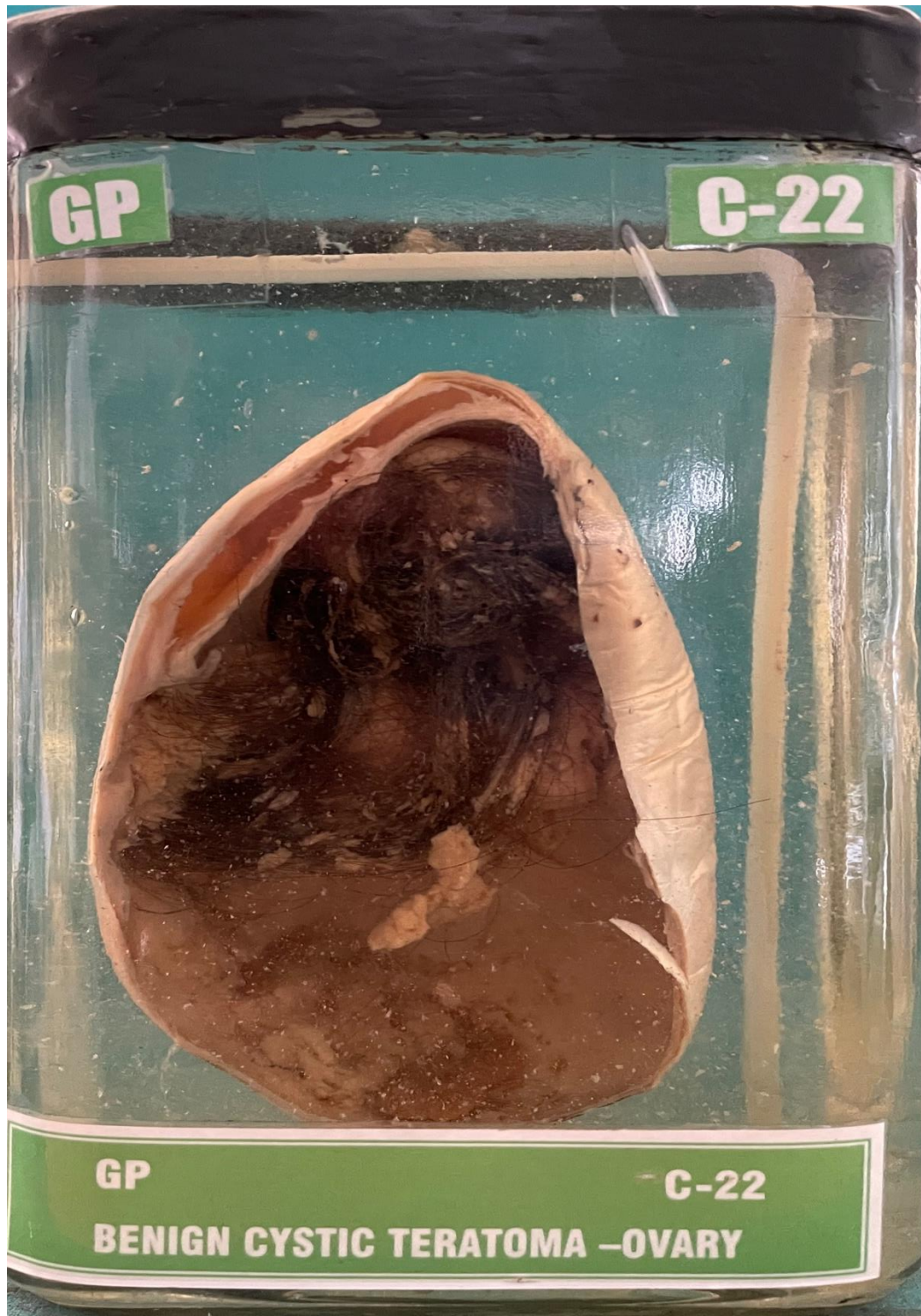

HISTORY:- Smt.Channawwa, aged 13 years, was admitted to KMC Hospital Belgaum, with complaints of a small mass in the ~~lower abdomen~~ lower abdomen, since 1 month. Recently mass is causing difficulty in micturation and defeacation. The girl has not yet attained menarche. It is diagnosed as ?Dermoid cyst right ovary

MACROSCOPY:- Specimen consists of cystic mass. Outer surface is uneven. Cut section of cyst shows a nodule in the centre surrounding which large ~~ker~~ tuft of hair are seen. At place, pale yellowish material (^{Sebaceous}~~Keratin~~) is seen.

MICROSCOPY:- Sections studied show a benign lesion comprised of elements of brain tissue, keratin material, stratified squamous epithelium and at places hair follicles.

IMPRESSION:- Benign cystic teratoma, ovary.

BGM:15/5/80.