

## D23 – MALIGNANT MELANOMA



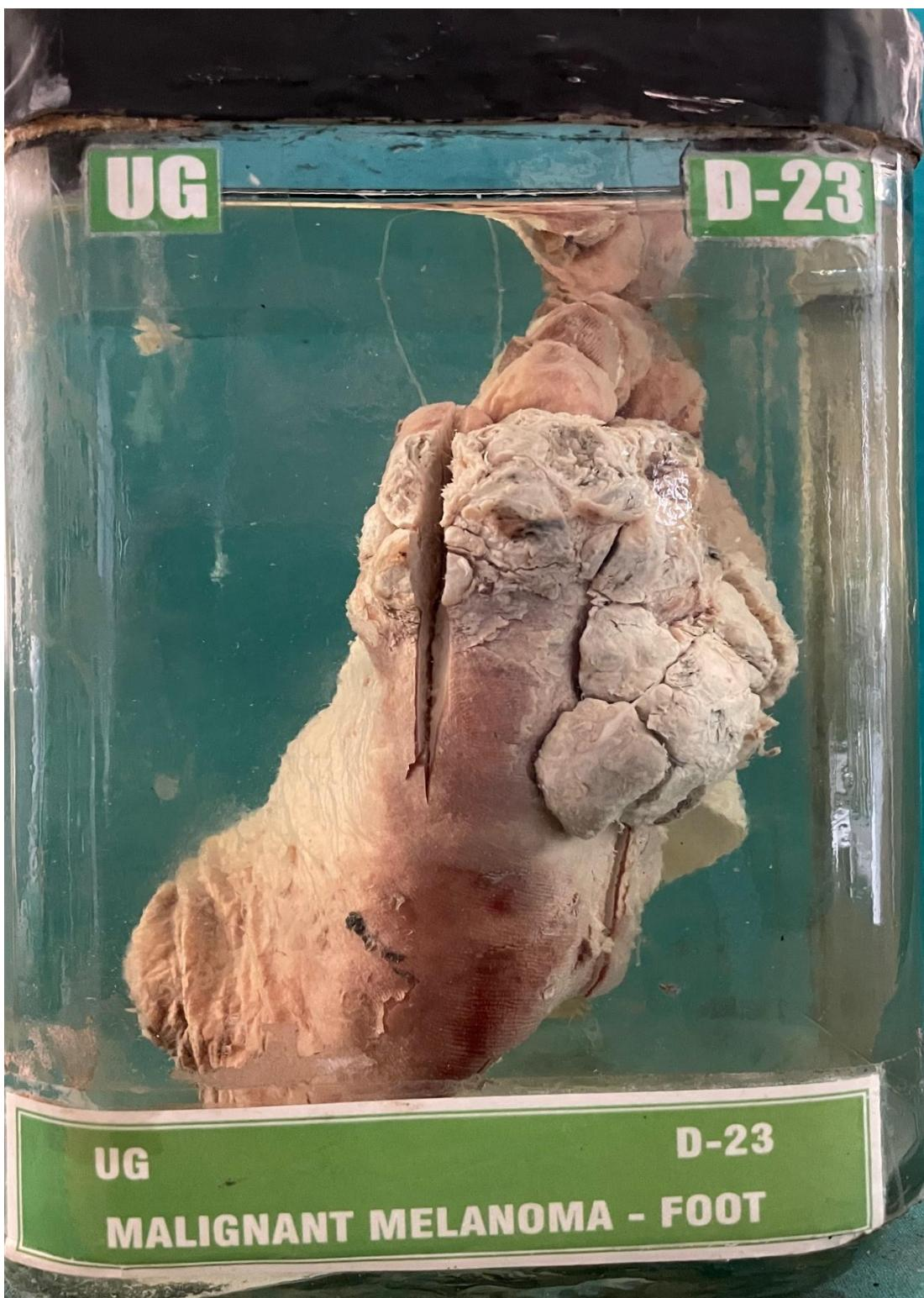

- Amputated specimen of foot.
- The plantar surface shows a large growth.
- The growth shows nodules of varying sizes.
- Some of the nodules are jet black in colour.

Impression:- Malignant - Melanoma - foot.